



IX VAM MEETING

Saint Girons (F), 19 – 20 - 21 June 2014

CLINICAL EMPLOYMENT of EXTRAORDINARY MERIDIANS IN MOTION DISORDERS OF THE DOG

ELIANA AMOROSI, DVM
SIAV / ItVAS

Italian Veterinary Acupuncture Society
Milano – Italy
elianaamorosi@virgilio.it
www.siav-itvas.org



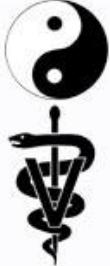

MAI

- **JING MAI (Main Channels)**
- **QI JING MAI (Extraordinary Channels)**
- **JING JIN (Tendon – Muscle Channels)**
- **JING BIE (Divergent Channels)**
- **LUO MAI (Collateral Channels)**
- **SUN LUO (Secondary Collateral Channels)**
- **CUOLI (Subcutaneous Channels)**



CLINICAL EMPLOYMENT of EXTRAORDINARY MERIDIANS IN MOTION DISORDERS OF THE DOG



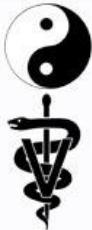

ENERGY IS ONE ONLY



MERIDIANS: SPECIALIZED ENERGY DEVICES



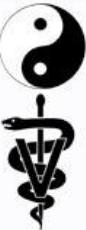

QI JING MAI

(EXTRAORDINARY MERIDIANS)

QI → extraordinary, wonderful, amazing, uncommon



**8 → symbology
(life - creation - rebirth)**

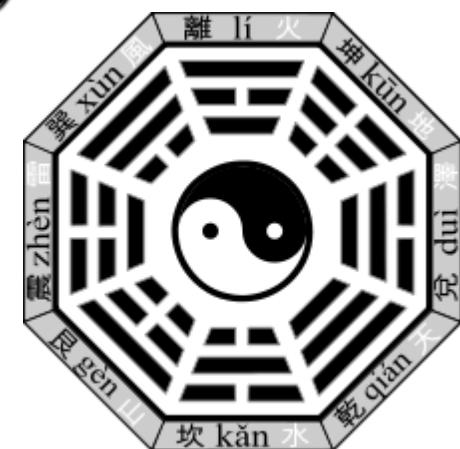

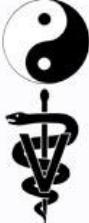

QI JING MAI

- # ✓ EMBRIONIC ENERGETIC STRUCTURES

✓ REPOSITORY AND TRANSPORTERS OF THE YUAN QI



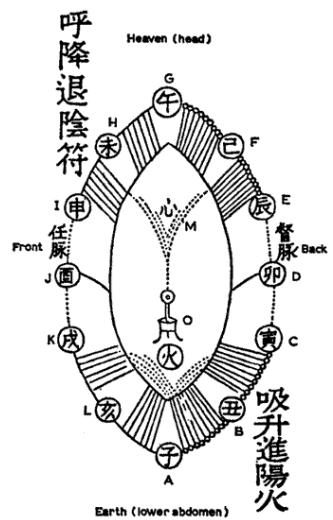

DEEP TREATMENT





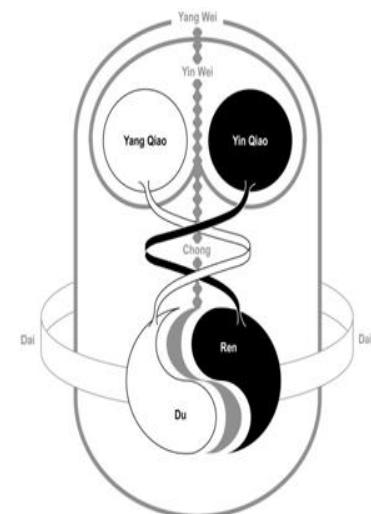

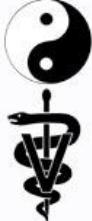

QI JINGMAI

-ORTHODOX COMBINATIONS-

CHONG MAI

SP 4

DU MAI

SI 3

REN MAI

LU 7

DAI MAI

GB 41

YIN WEI MAI

PC 6

YANG QIAO MAI

BL 62

YIN QIAO MAI

KI 6

YANG WEI MAI

TH 5



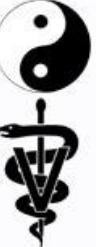

QI JING MAI / 6 LEVELS

ENERGETIC LEVEL	QI JING MAI
TAI YANG BL 1 – BL 67	SI 3 – BL 62
SHAO YANG TH 21 – GB 44	TH 5 – GB 41
YANG MING ST 1 – ST 45	/
TAI YIN CV 12 – SP 1	LU 7 – SP 4
SHAO YIN CV 23 – KI 1	KI 6
JUE YIN CV 18 – LR 1	PC 6



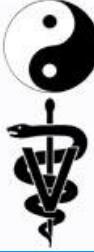

CLINICAL METHODOLOGY

“Monitoring the Door following the Voice”

1. Master acupoint of the Extraordinary Meridian more important for therapy
 2. After locating sensitive acupoints along this meridian by palpation, these must be treated putting needles in these points, or more rarely by moxa or tuina
 3. Use the Master Point of a second Extraordinary Meridian, to support/integrate/complete the action of the first employed Extraordinary Meridian



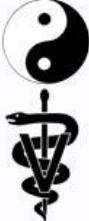

QI JING MAI

- HETERODOX COMBINATIONS -

DU MAI SI 3	CHONG MAI SP 4
DU MAI SI 3	DAI MAI GB 41
DU MAI SI 3 YANG CHAO MAI BL62	DAI MAI GB 41 YANG WEI MAI TH5
DU MAI SI 3	YANG WEI MAI TH 5
YANG WEI MAI TH 5	YIN WEI MAI PC 6
DU MAI SI 3	REN MAI LU7

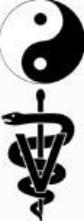

QI JING MAI

- HETERODOX COMBINATIONS -

DU MAI
SI 3

CHONG MAI
SP 4



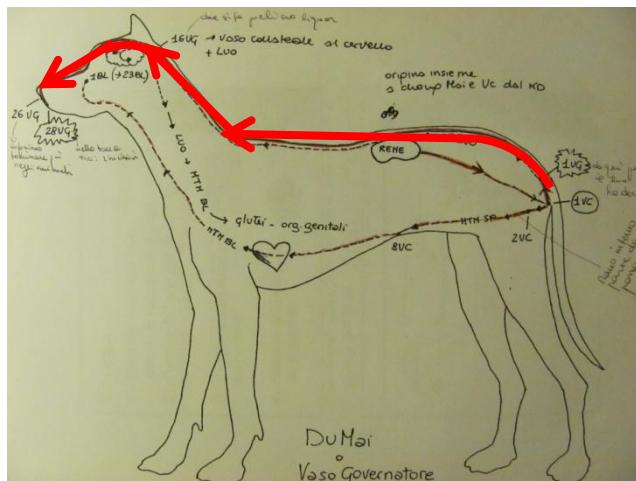

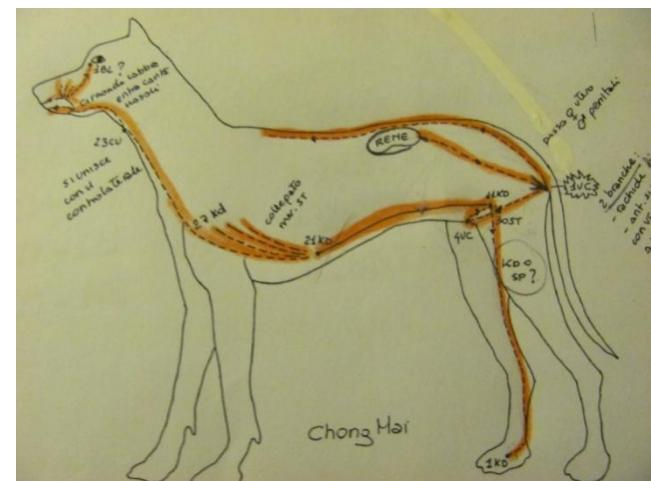

- ✓ Deficit of Xue with medullar degeneration
- ✓ Column surgery



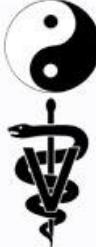

SI3 – SP4

- ✓ Female crossbreed
 - ✓ 10 years old
 - ✓ Hearth tipology.
- ✓ Arthrosis column (lumbar) with neurological deficit



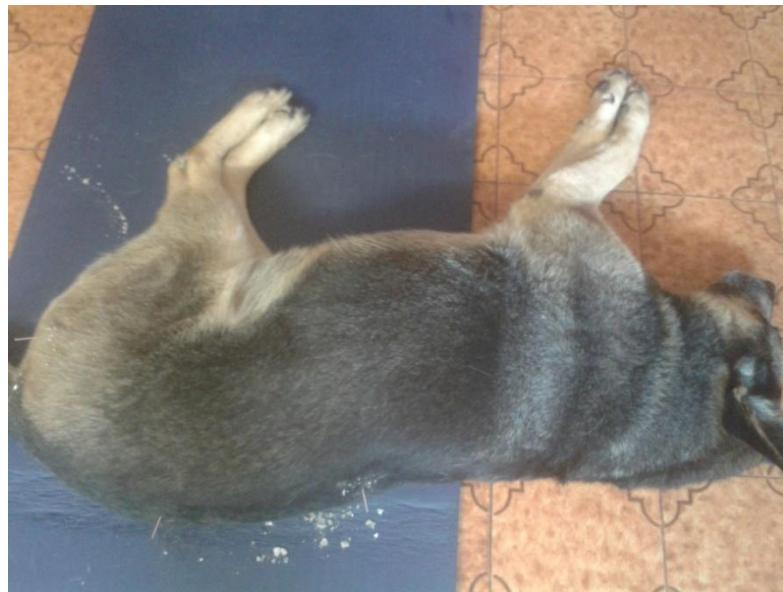

**SI3 left - SP4 right - GV1 - GV3 - GV6 - GV9
- GV14 - Bai Hui - BL11 - BL20. Moxa on the
needles and on the Back Shu Points**



QI JING MAI
- HETERODOX COMBINATIONS

✓ German Shepherd

✓ 12 years

✓ Female neutered

✓ Diagnosis: deforming osteoarthritis column / fore paws,
atassia hind limbs





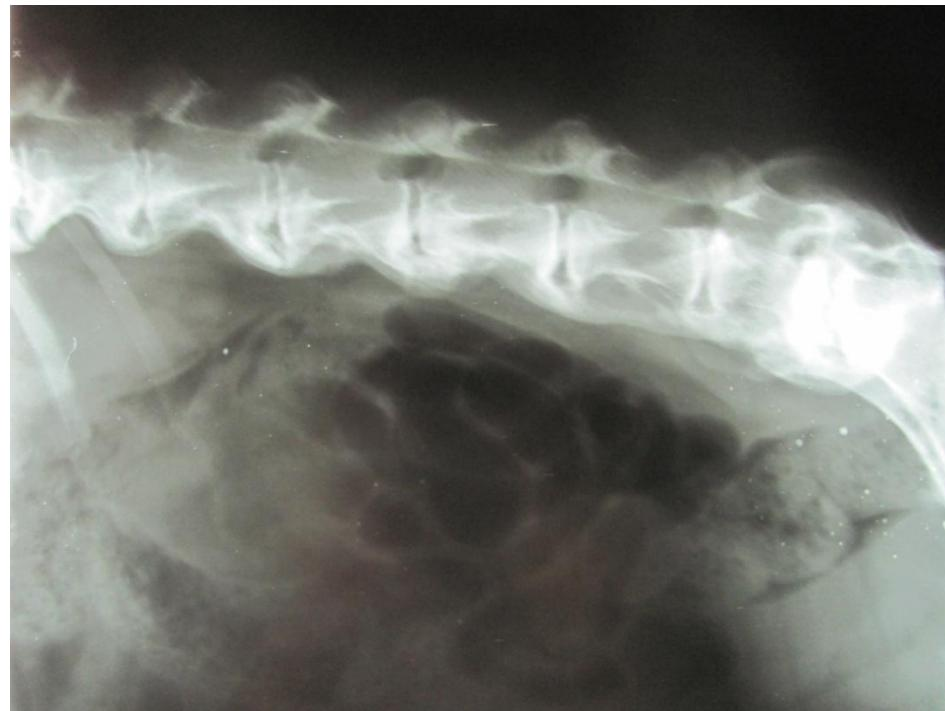

Acupuncture treatment

- 1. SI3 left - GB41 right - CV15 - GV1 - GV3 - GV6 - GV9**

→ Marked worsening **electroacupuncture**

- 2. SI3 left - SP4 left - BL16 - GV1 - GV3 - GV6 - GV9 - ST36 - LI10 - CV17.** Moxa on the needles, Back Shu and GV. Wei Jian: 3 minutes at the end of the Acupuncture session.
→ Great improvement

- 3. SI3 left - SP4 right - BL11 - GV1 - GV3 - GV6 - GV9 - ST30 - KD21 - Ba Feng.** Moxa on the needles, Back Shu and GV. Wei Jian: 3 minutes at the end of the Acupuncture session.
→ Decisive improvement



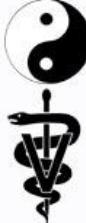

QI JING MAI - HETERODOX COMBINATIONS -

DU MAI
SI 3

DAI MAI
GB 41



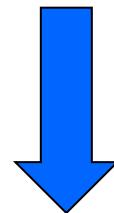

- ✓ **Joints affections (*Shao Yang*)**
 - ✓ **Hip Dysplasia**
 - ✓ **Pelvic problems**



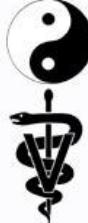

QI JING MAI
- HETERODOX COMBINATIONS -

DU MAI

SI 3

YANG CHAO MAI

BL62

DAI MAI

GB 41

YANG WEI MAI

TH5

- ✓ **Strengthen, move and structure the whole Yang**
 - ✓ **SI3 - GB41 on the left**
 - ✓ **BL62 - TH5 on the right**

SI3 - GB41

BL62 - TH5

- ✓ Female Labrador
 - ✓ 16 years old
- ✓ Arthrosis column (thoracolumbar)
- ✓ Hip and elbows dysplasia

**SI3 left – BL62 right
TH5 left – GB41 right
GB44 – TH21
BL1 – BL67
Moxa on the needles
and on the Back Shu
Points**



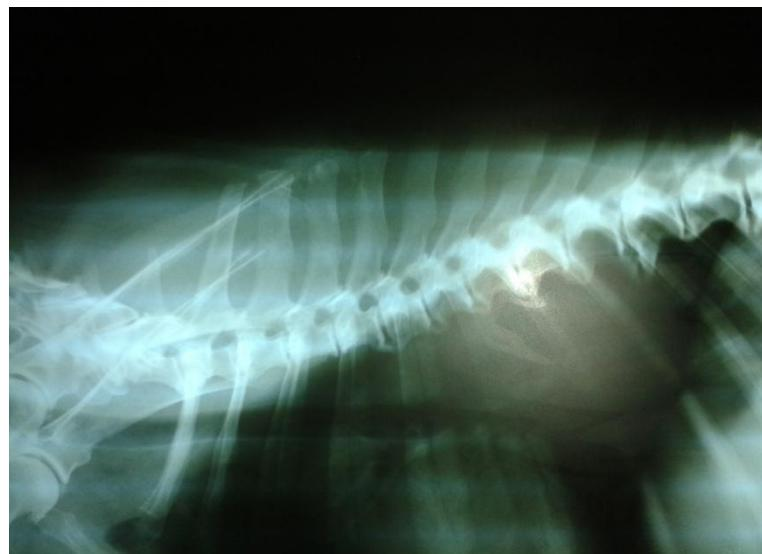

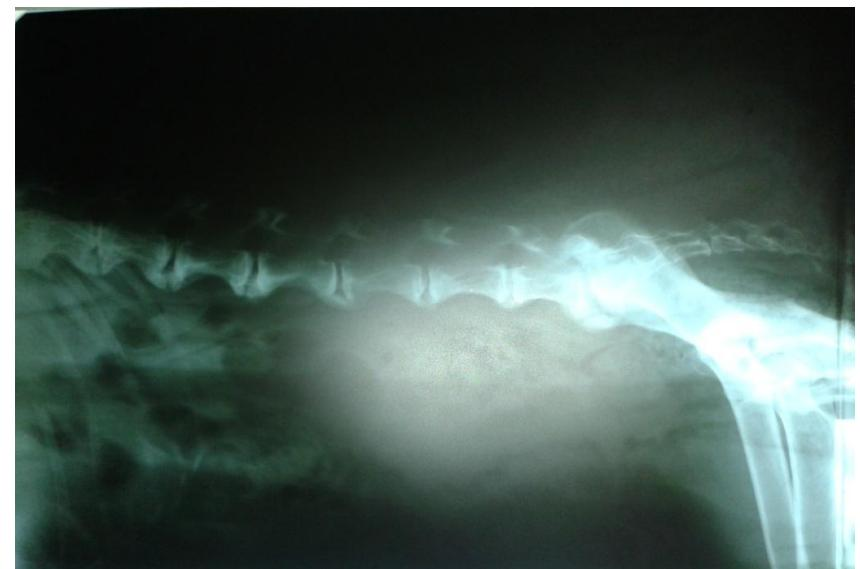

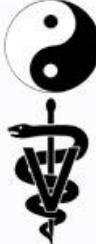

QI JING MAI

- HETERODOX COMBINATIONS -

DU MAI
SI 3

YANG WEI MAI
TH 5



- ✓ **New acute phase in chronic osteoarticular diseases**
- ✓ **New acute phase in chronic disc diseases**



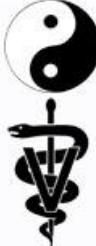

SI3 – TH5



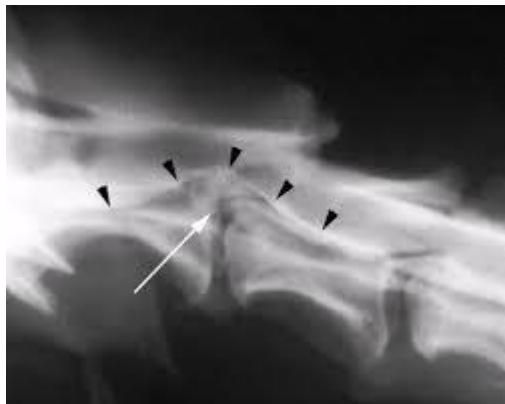

- ✓ Male Pekinese
- ✓ 9 years old
- ✓ Multiple herniated discs (cervical): 3 surgeries

Usual treatment:

**SI3 left - SP4 right - GV1 - GV3 - GV6 - GV9
- GV14 - Bai Hui - BL11 - BL20. Moxa on the
needles and the Back Shu Points**

After an exacerbation:

**SI3 - TH5 - GV14 - GV4- BL11 - BL23-
GB34. Moxa on the needles and the Back
Shu Points**

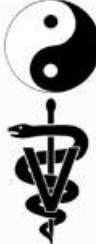

QI JING MAI

- HETERODOX COMBINATIONS -

YANG WEI MAI
TH 5

YIN WEI MAI
PC 6



- ✓ **Chronic carpal diseases**
- ✓ **Altered healing processes**
- **bone deformities, swellings**
- ✓ **Antiaging: slows down the degenerative processes**



TH5 – PC6



- ✓ Female crossbreed
- ✓ 16 years old
- ✓ Atassia hind limbs
- ✓ Hip dysplasia



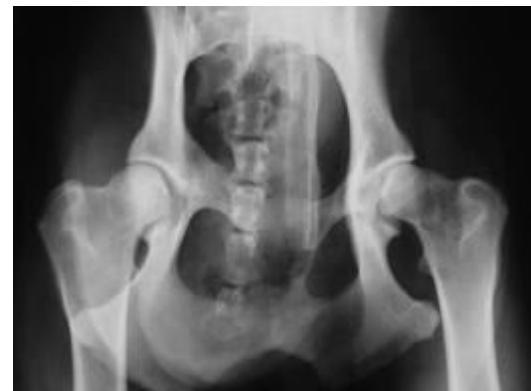

TH5 – PC6 bilateral

GB41 on the left

BL19 – GB30 bilateral

At the end of the Acupuncture session: Wei Jian



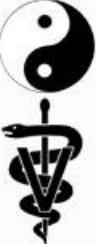

***QI JING MAI*
- HETERODOX COMBINATIONS -**

DU MAI
SI 3

REN MAI
LU 7



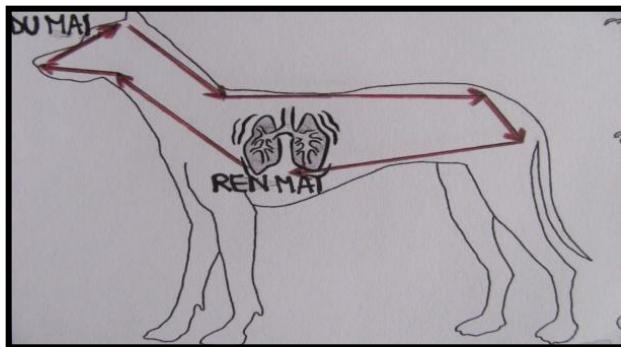

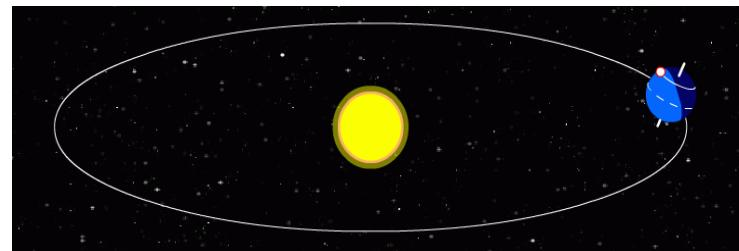

Small Orbit

- ✓ Equilibrating of Yang and Yin
- ✓ At the end of a cycle of acupuncture
- ✓ After an important surgery (amputation)